PC

Panchavati Care Hospital
Multispeciality hospital · 24 x 7 emergency

Peth Road, Panchavati, Nashik 422003
Tel: +91 253 262 9000
ipd@panchavaticare.example

X-RAY CHEST PA VIEW

Patient Name	**: Mrs. Sunita Deshmukh**	Accession No.	: PC-XR-26-08035
Age / Sex	: 58 Y / Female	Modality	: Computed radiography (CR)
Patient ID	: LCM-10233	Study Date	: 03/08/2026
Referred By	: Dr. Ananya Rao	Reported	: 03/08/2026 01:30 PM

CLINICAL DETAILS

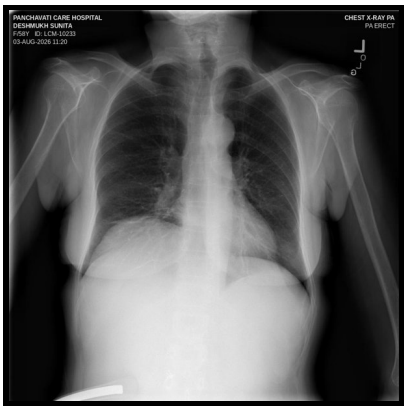
Fever with cough and right-sided chest pain for 4 days. Diabetic.

FINDINGS

Patchy homogeneous opacity in the right lower zone with air bronchograms, obscuring the right hemidiaphragm medially. Left lung clear. Cardiac size normal. Costophrenic angles clear.

IMPRESSION

1. Right lower lobe consolidation — likely infective. Follow-up radiograph after treatment advised.



Key image

Kindly correlate clinically. Not valid for medico-legal purposes.

Dr. Sanjay Wagh
MD (Radiology)